

Psoriasis,LP,hair disorders

Psoriasis



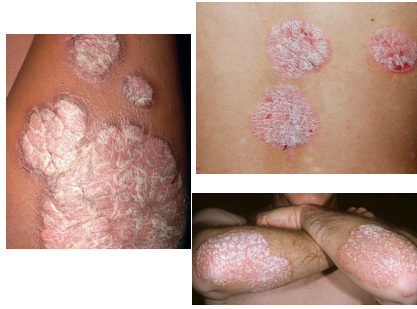

Plaque psoriasis

Symmetrical



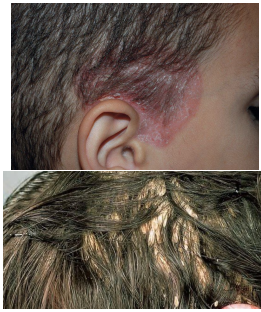

Scalp Psoriasis

Scalp is common site



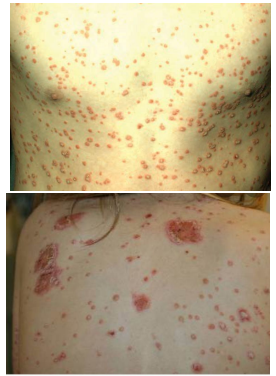

Dotted psoriasis

In children after URTI (commonly in trunk)



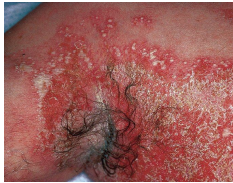

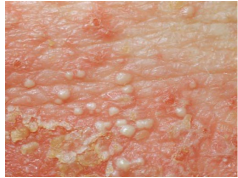

Pustular psoriasis

Trigger factors associated (pgncy, stress, trauma, withdraw of C.S)



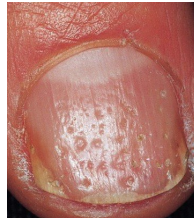

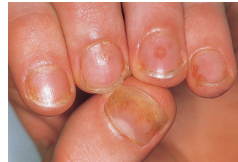

Pitting nail ,oil spot & onycholysis

Signs of (nail psoriasis)



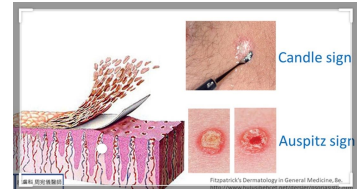

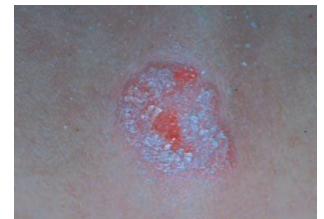

Auspitz sign

Lichen planus



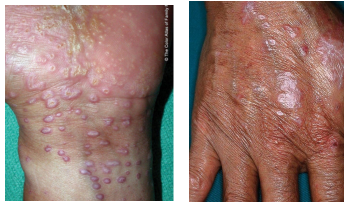

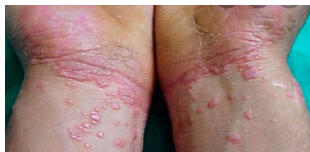

Lichen planus

5P (polygonal, plane, purple, pruritic, papules)
Volat aspect of wrist is common site.



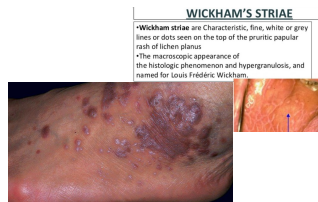

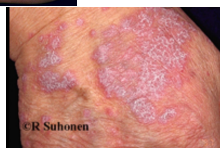

Wickham's striae

Dx sign of LP
Nxt. Stp > exm. of (Nail , orl.cvtly, hair)



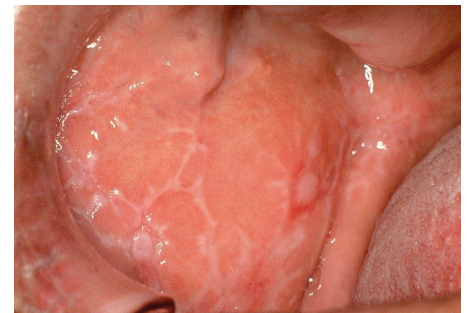

Mouth LP (reticular type)



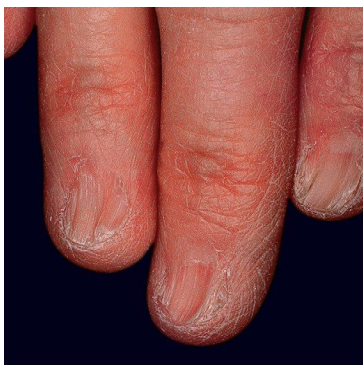

Nail LP



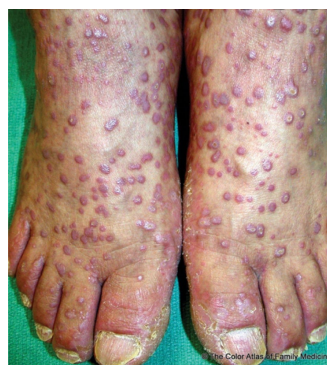

Foot LP

Lateral thinning, longitudinal ridging ,fissuring, ptyregum
الانفراج للاحم وي الاطراف



Hair disorders

Non scarring alopecia



Classification

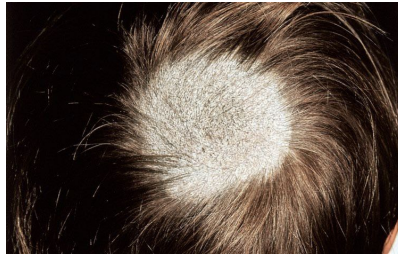

tinea capitis

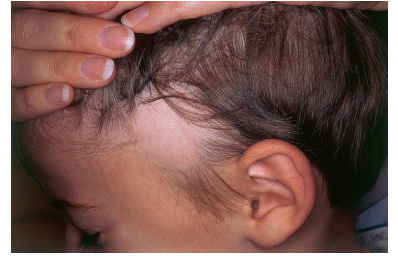

Alopecia areata

Normal underlying skin Non scarring

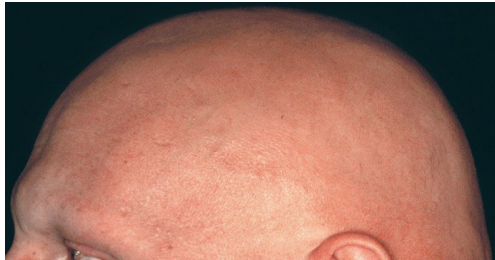

Alopecia areata (totalis)



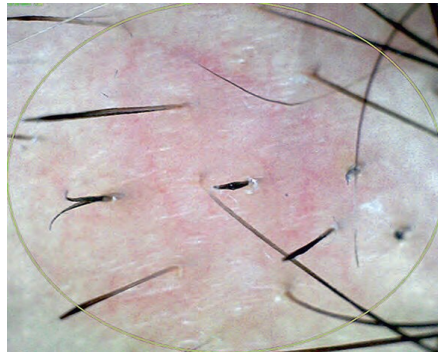

exclamation mark

Hall mark of alopecia areata



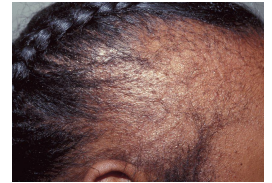

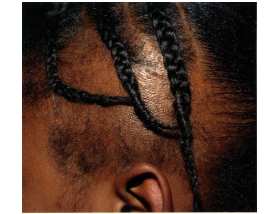

Traction alopecia

Non scarring



Trichotillomania

Teenagers (psychological)



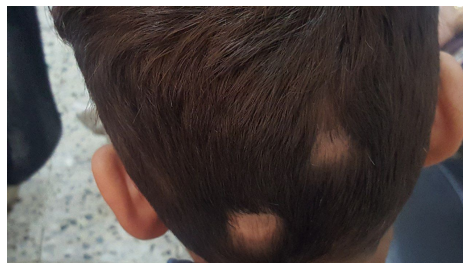

alopacia areata

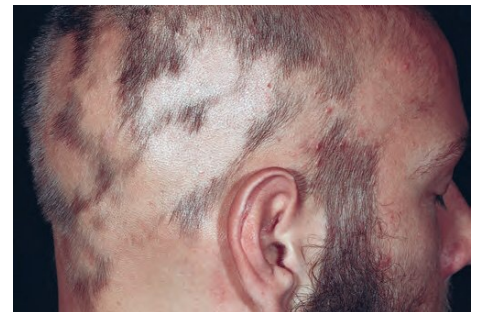

alopacia areata

scaring alopecia



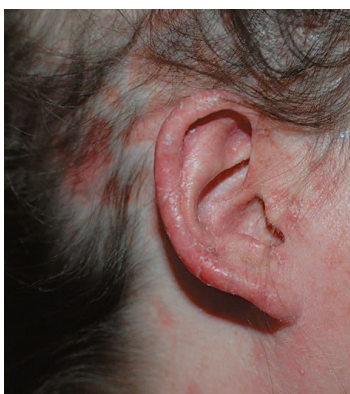

Discoid lupus erythematosus



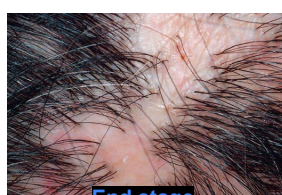

End stage



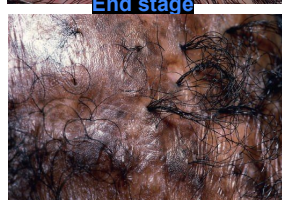

Baby hair (tufted)



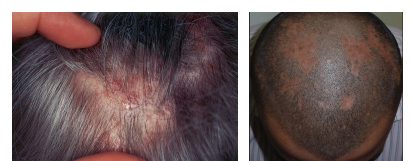

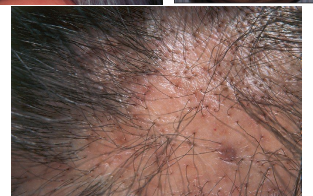

Lichen planopilaris

LP of hair (peri follicular erythema & scale)